



CARDIORISK AAA SCREENING

Patient Name: NICHOLSON, CHARLIE Date: 03-27-2025

DOB: 05/17/1969 Sex: M

Referring Provider: AMY BASS

Vascular Technician: TIFANY DOUGLAS

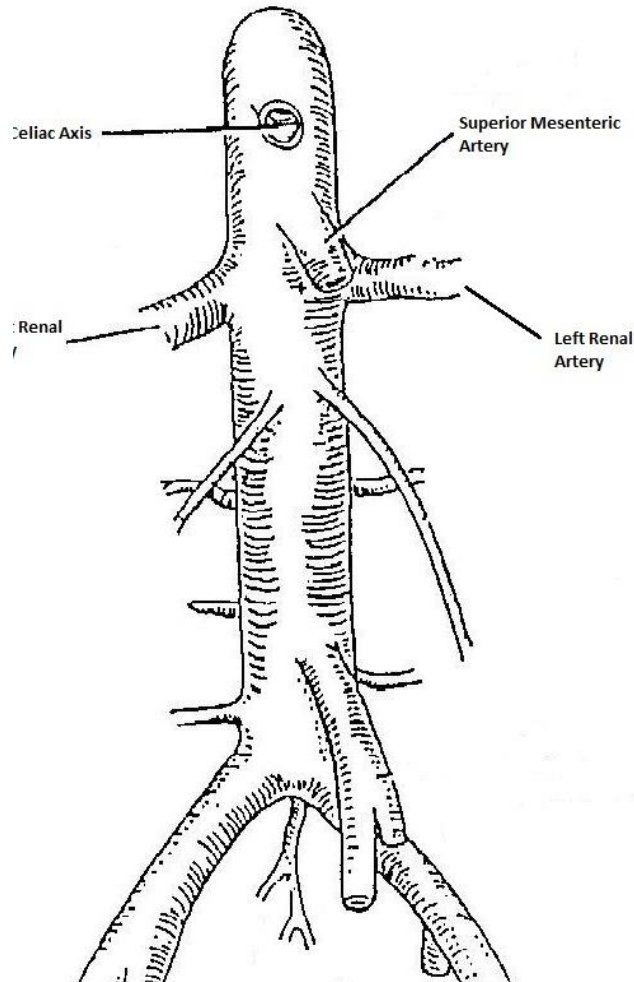

Aorta Prox

2.2 cm Trans X 2.2 cm AP

Aorta Mid

2.0 cm Trans X 2.1 cm AP

Aorta Distal

1.8 cm Trans X 2.0 cm AP

Comments: No Abdominal Aortic Dilatation / Aneurysm was identified in the submitted images. No plaque was identified in the submitted images.



